


PATIENT PRESENTING CLINICAL SIGNS

Kobe Roicki History: Suspected septic abdomen – neoplasia/foreign body.

SPECIES Physical Examination: N/A.

Feline Urinalysis: N/A.

CBC: N/A.

BREED Serum Biochemistry: N/A.

DSH Radiographic Findings: N/A.

SEX ULTRASONOGRAPHIC EXAMINATION OF THE ABDOMEN
MN *Urinary System*

Age Full urinary bladder with a normal thickness and echogenic appearance of the wall. Normal anechoic urine with no sediment or uroliths evident.

8 years Normal trigone area, proximal urethra (0.3 cm), and iliac blood vessels.

WEIGHT Normal iliac lymph nodes. Ureters not visualized.

11 # Normal renal size (left 3.7 cm, right 3.3 cm), increased echogenic appearance, some loss of cortico-medullary differentiation, and normal pelvis, and capsule.

INTERPRETED BY *Reproductive System*

Remo Lobetti, BVSc, MMedVet (Med), PhD, Dipl. ECVIM
N/A.

Adrenal Glands

Normal position, echogenic appearance, size, and shape. Left 0.42 cm, right 0.39 cm.

Spleen

Normal size (0.8 cm) and echogenic appearance. Smooth homogenous parenchyma, normal vasculature, and regular curvilinear capsule. No evidence of inflammatory, neoplastic, infarction, or infiltrative changes noted. Multiple myelolipomas.

Liver

Normal size, echogenic appearance, portal markings, and regular curvilinear capsule. No nodules or masses evident. Full gall bladder containing normal anechoic bile. Normal thickness and echogenic appearance of the gall bladder wall. Normal bile duct (0.2 cm).

Gastrointestinal

Normal appearance of the stomach, duodenum, small intestine, and colon with no loss of layering, normal wall thickness (duodenum 0.2 cm, jejunum 0.36 cm) and peristaltic activity, and no distension of the lumen. Fluid filled stomach. Irregular hypoechogenic mural jejunal mass (2.6 x 5.3 cm). Small amount of trapped air within the mass and hyperechogenic appearance of the surrounding mesentery.

DATE

2/2/23

INVOICE

303848

REFERRING VET

Dr Lawrence

HOSPITAL NAME

Oviedo Veterinary Care and Emergency

IMAGING PERFORMED BY

Sonya Myers, DVM



PATIENT *Pancreas*

Kobe Roicki

Normal size (right 0.9 cm) and echogenic appearance. Regular capsule. Normal echogenic appearance of the mesentery and fat surrounding the pancreas.

SPECIES *Free Abdomen*

Feline

Normal mesenteric lymph nodes (0.9 cm).
Large amount of cellular ascites.

BREED

DSH

ULTRASONOGRAPHIC FINDINGS

Primary Findings:

SEX

- Jejunal mass.
- Ascites.

MN

Age

Secondary Findings:

8 years

- Age-related renal changes.

WEIGHT

11 #

INTERPRETATION OF THE FINDINGS & FURTHER RECOMMENDATIONS

The most likely etiology for the jejunal mass would be neoplasia (lymphoma, carcinoma) with granuloma a differential diagnosis. With the trapped air present, hyperechogenic mesentery and ascites, perforation with peritonitis needs to be considered.

Further assessment would be 3-view thoracic radiographs, analysis of the ascitic fluid, and FNA cytology of the mass. If there is no evidence of metastatic disease, laparotomy should be considered, which could be both diagnostic and therapeutic.

Specific therapy would be dependent on an etiological diagnosis.

INTERPRETED BY

Remo Lobetti, BVSc,
MMedVet (Med), PhD, Dipl.
ECVIM

IMAGING PERFORMED BY

Sonya Myers, DVM

HOSPITAL NAME

Oviedo Veterinary Care and
Emergency

REFERRING VET

Dr Lawrence

INVOICE

303848

DATE

2/2/23



PATIENT

Kobe Roicki

SPECIES

Feline

BREED

DSH

SEX

MN

Age

8 years

WEIGHT

11 #

INTERPRETED BY

Remo Lobetti, BVSc,
 MMedVet (Med), PhD, Dipl.
 ECVIM

IMAGING PERFORMED BY

Sonya Myers, DVM

HOSPITAL NAME

Oviedo Veterinary Care and
 Emergency

REFERRING VET

Dr Lawrence

INVOICE

303848

DATE

2/2/23

IMAGES

Small intestinal mass





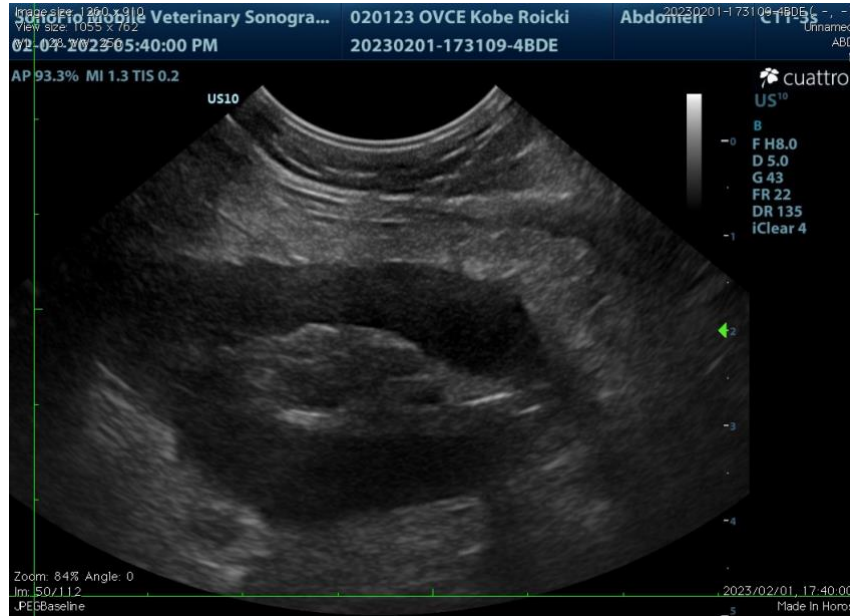

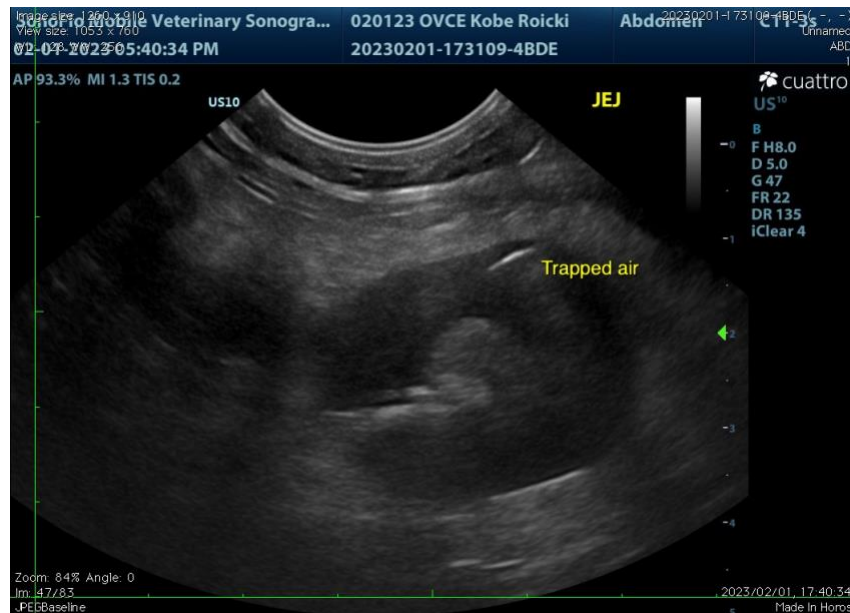

PATIENT Stomach

Kobe Roicki

SPECIES

Feline

BREED

DSH

SEX

MN

Age

8 years

WEIGHT

11 #



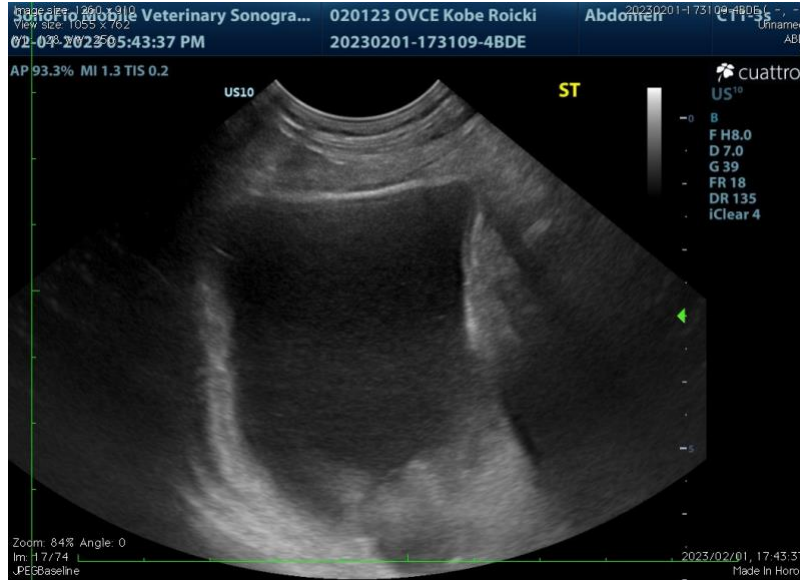

Ascites

INTERPRETED BY

Remo Lobetti, BVSc,
 MMedVet (Med), PhD, Dipl.
 ECVIM

IMAGING PERFORMED BY

Sonya Myers, DVM

HOSPITAL NAME

Oviedo Veterinary Care and
 Emergency

REFERRING VET

Dr Lawrence



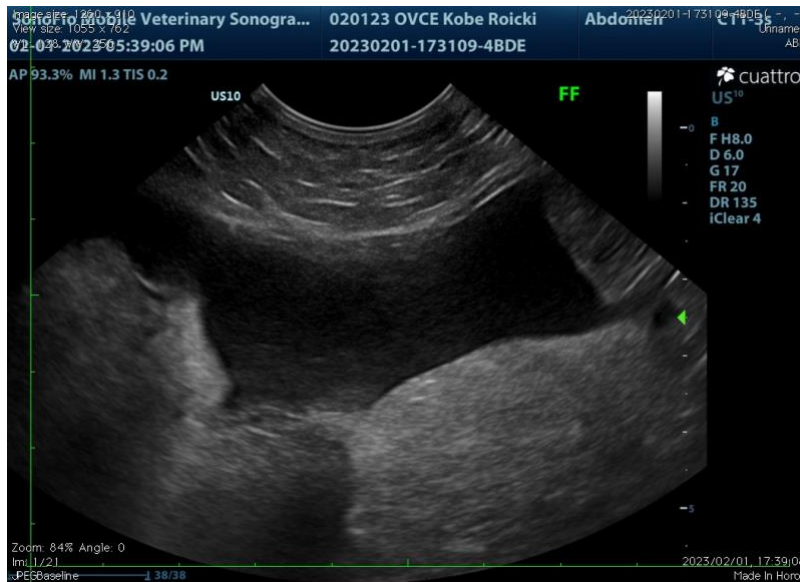

INVOICE

303848

DATE

2/2/23

The information and recommendations provided are based on the images presented by the referring veterinarian. No evaluation can be communicated regarding pathology that was not visible in the image/video clips provided.

Thank you for this referral. If the clinical or image interpretation does not parallel your findings or if I can be of any further assistance, please contact me.

Remo Lobetti, BVSc, MMedVet (Med), PhD, Dipl. ECVIM (Internal Medicine)
rlobetti@mweb.co.za